ATLANTO-AXIAL INSTABILITY

Joint & Spine Chiropractic
Auto Accidents
Neck, Back, Joint Pain

FIELDING CLASSIFICATION OF CERVICAL INSTABILITY

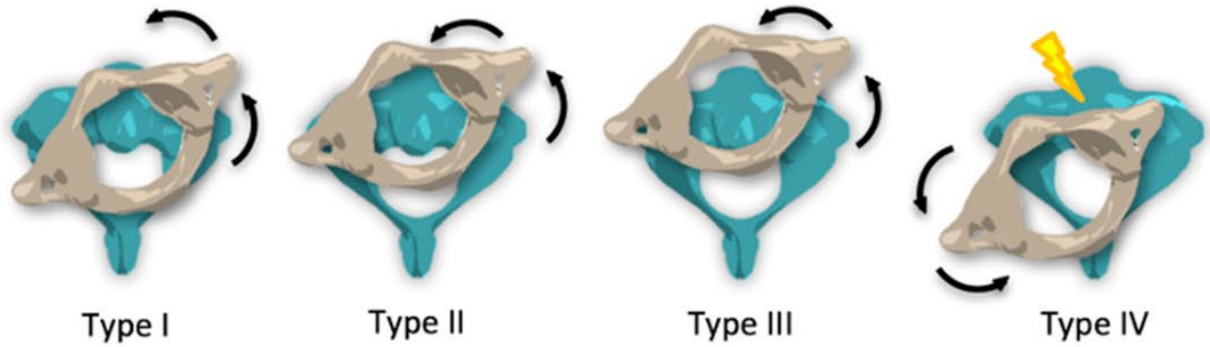

Risk of developing spinal cord compression

Type I	Type II	Type III	Type IV
No subluxation, fixed rotation of C1 and C2, <3 mm anterior dislocation	Unilateral anterior atlantoaxial subluxation, 3–5 mm anterior dislocation	Bilateral anterior atlantoaxial subluxation of C1, >5 mm anterior dislocation	Posterior subluxation of C1 in combination with either a fractured dens axis or congenital dens aplasia

Joint & Spine Chiropractic, LLC

602 Broadway
Camden, NJ 08103

1 Sheppard Road - Ste 703
Voorhees, NJ 08043

www.camdempaincenter.com
(856) 338-9125